

L'examen de la cavité buccale

Dr G. De Maria

**Service de Chirurgie Maxillo-
Faciale et Chirurgie Buccale**



Anatomie

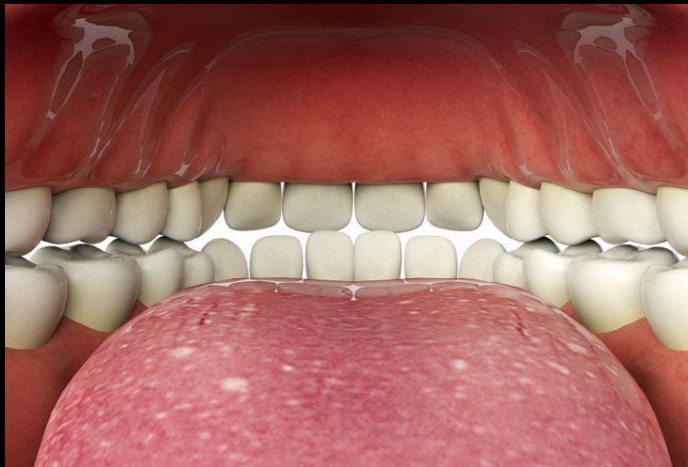

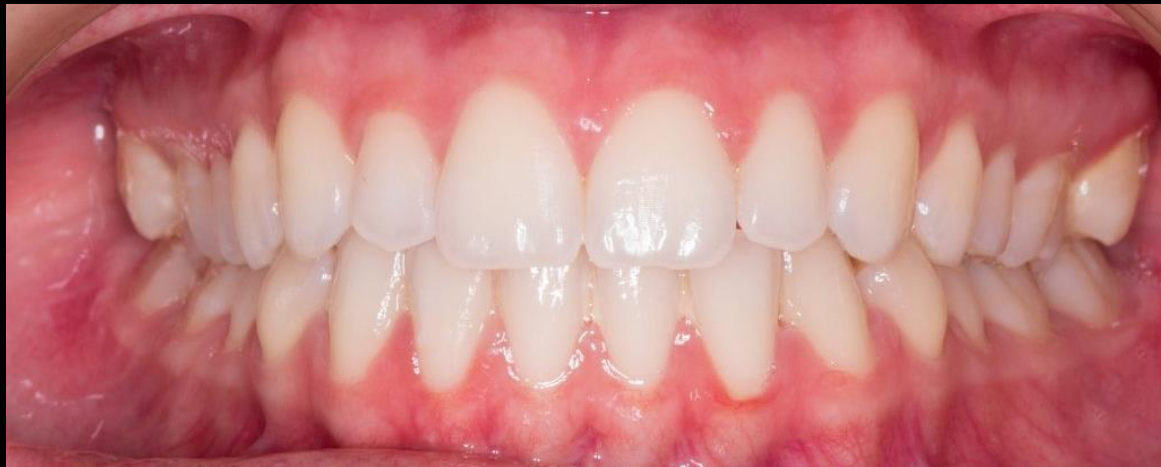

Anatomie

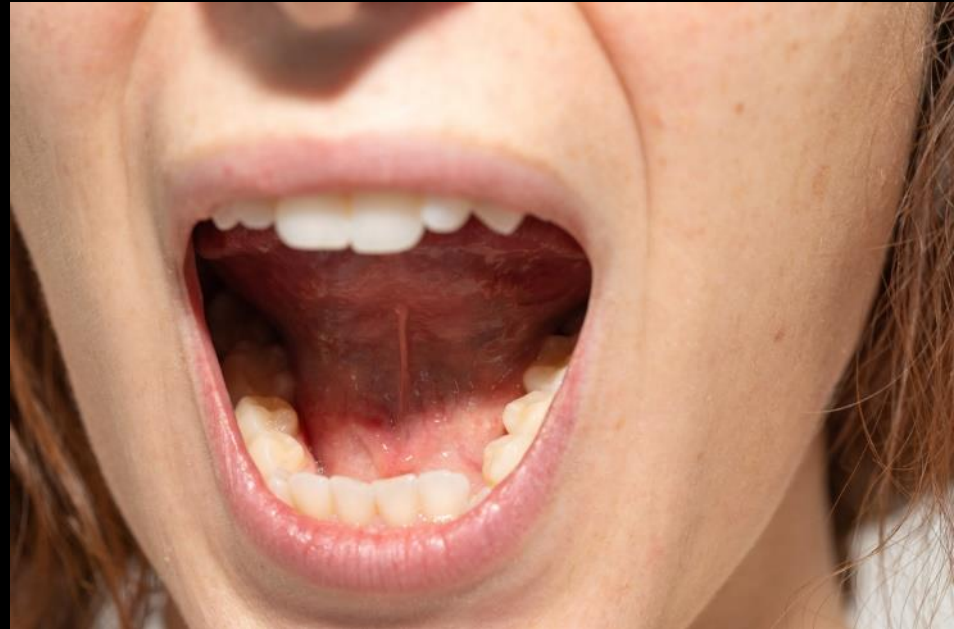

Anatomie

COUPE DE LA DENT



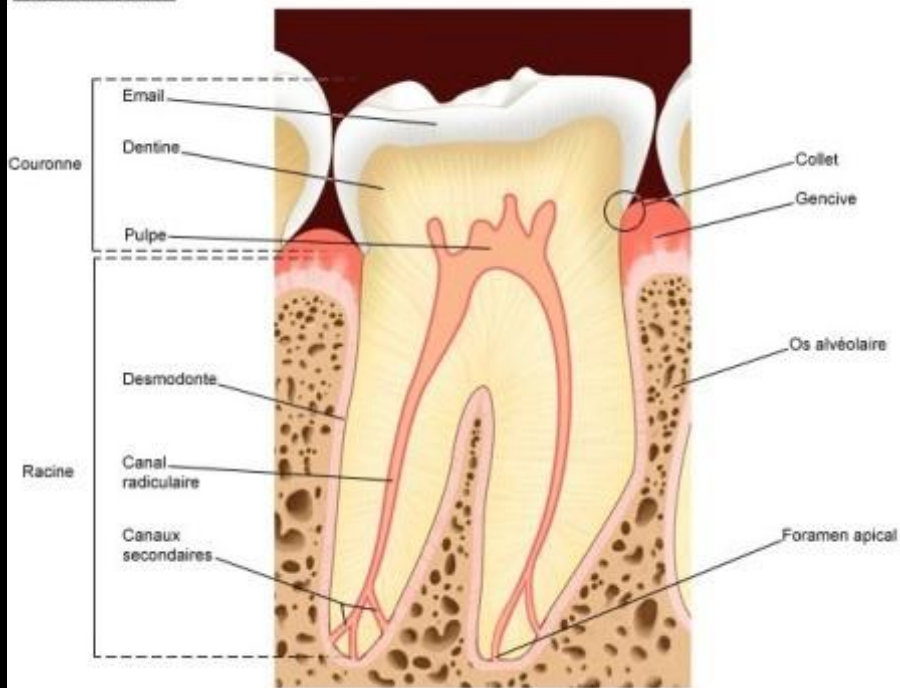

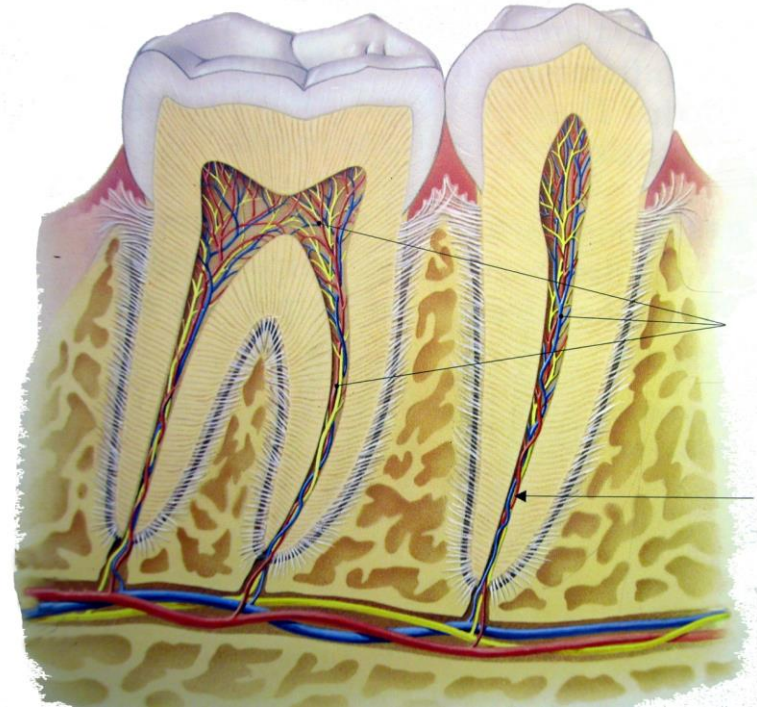

Anatomie



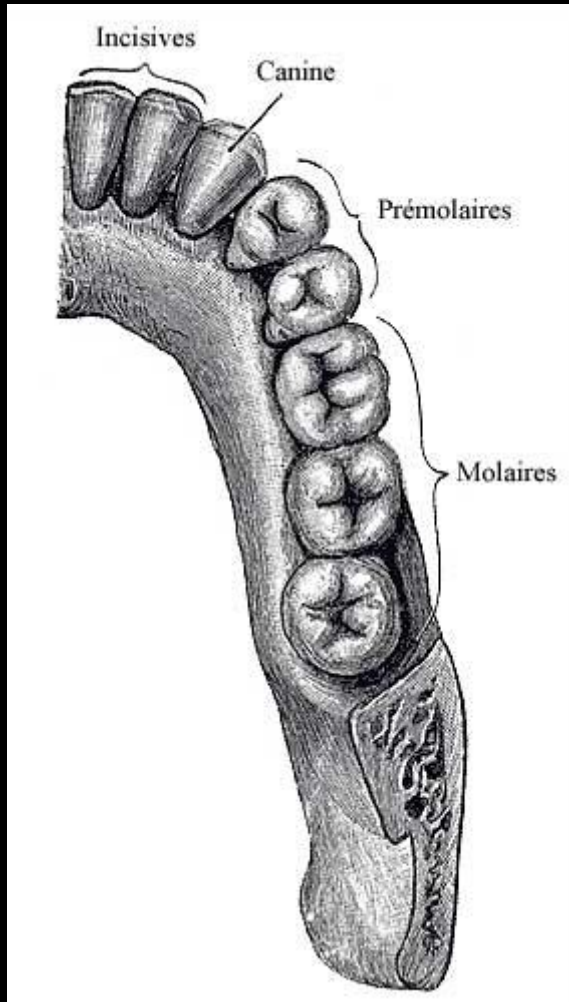

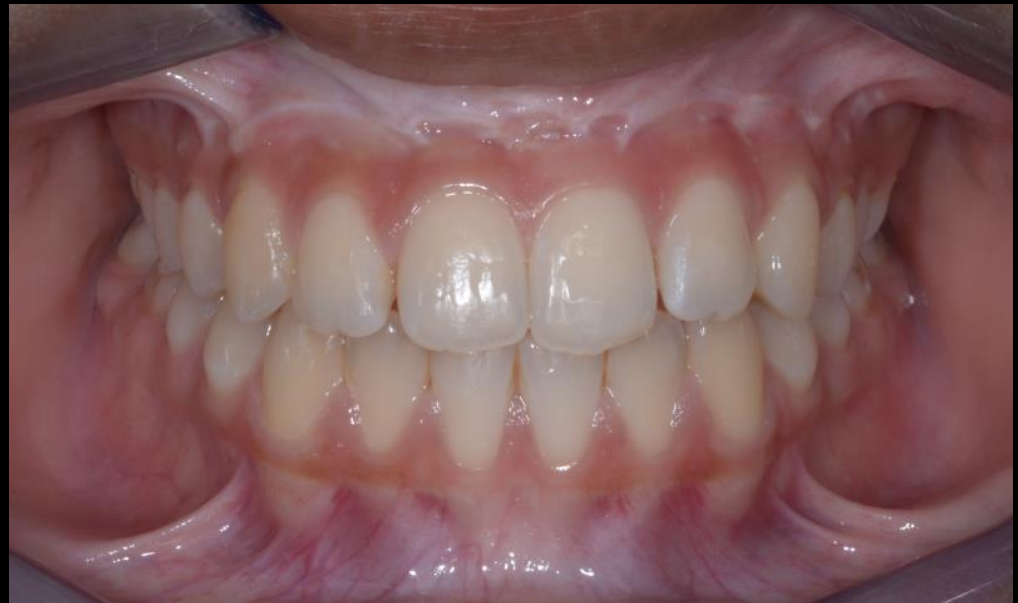

Anatomie

1

2

3

4



Anatomie



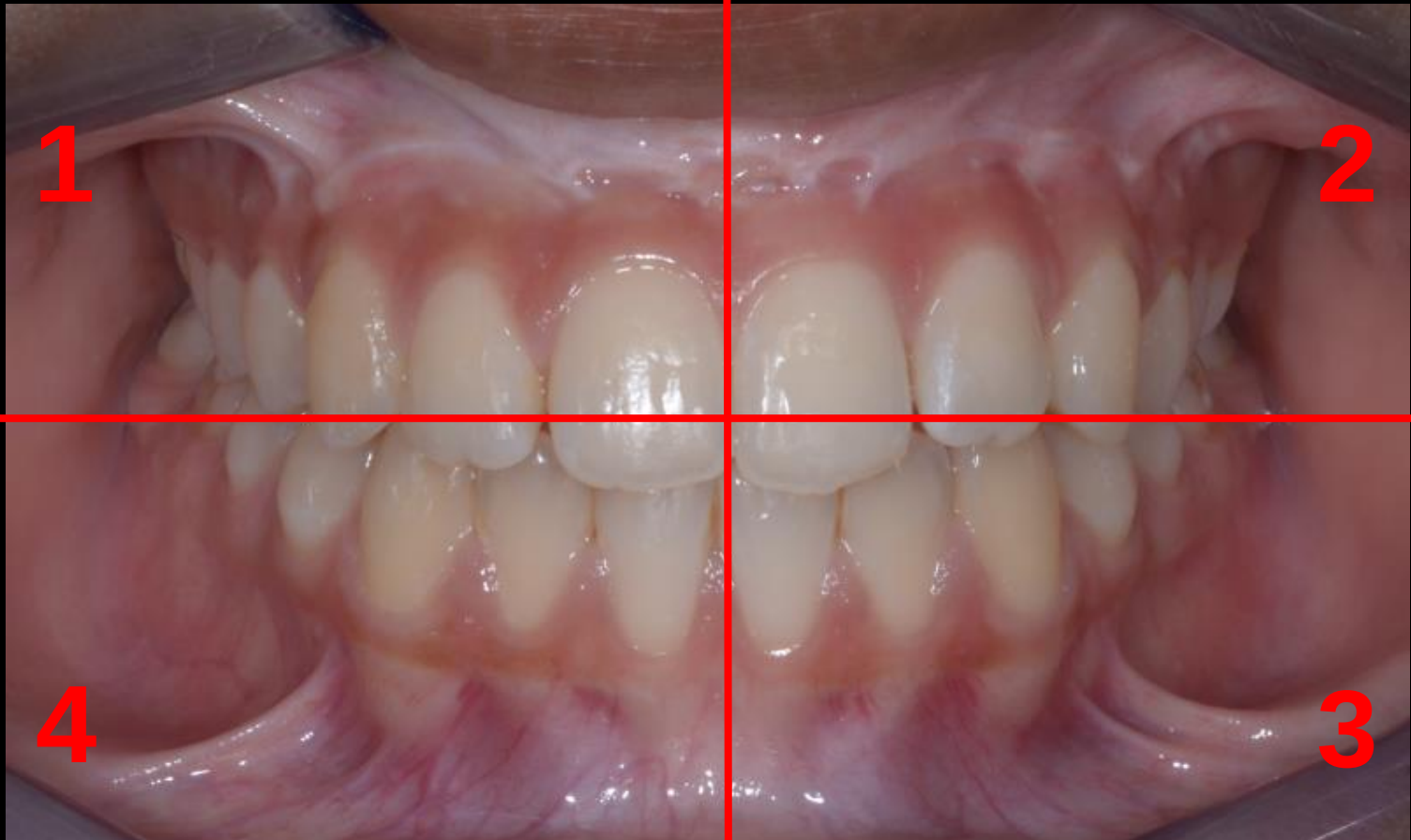

Anatomie



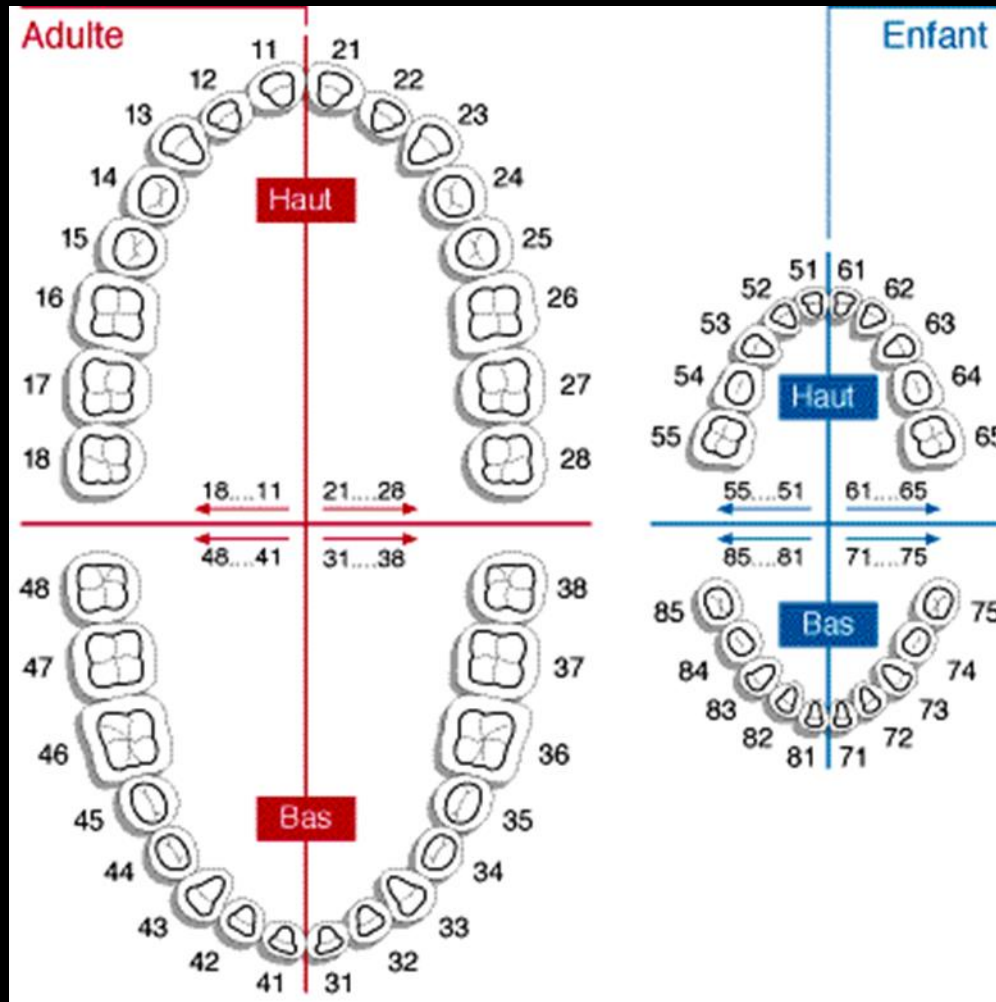

Anatomie



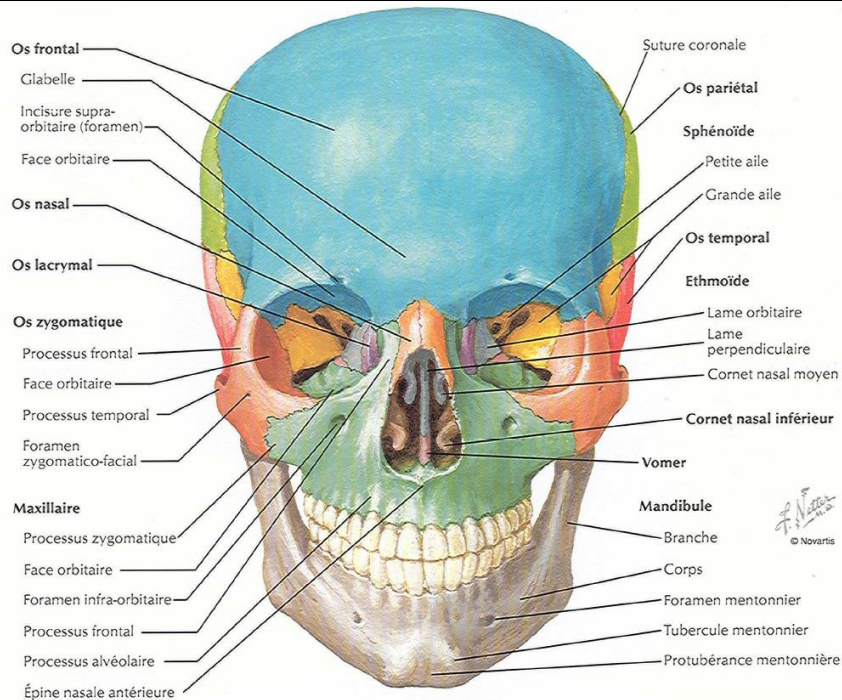

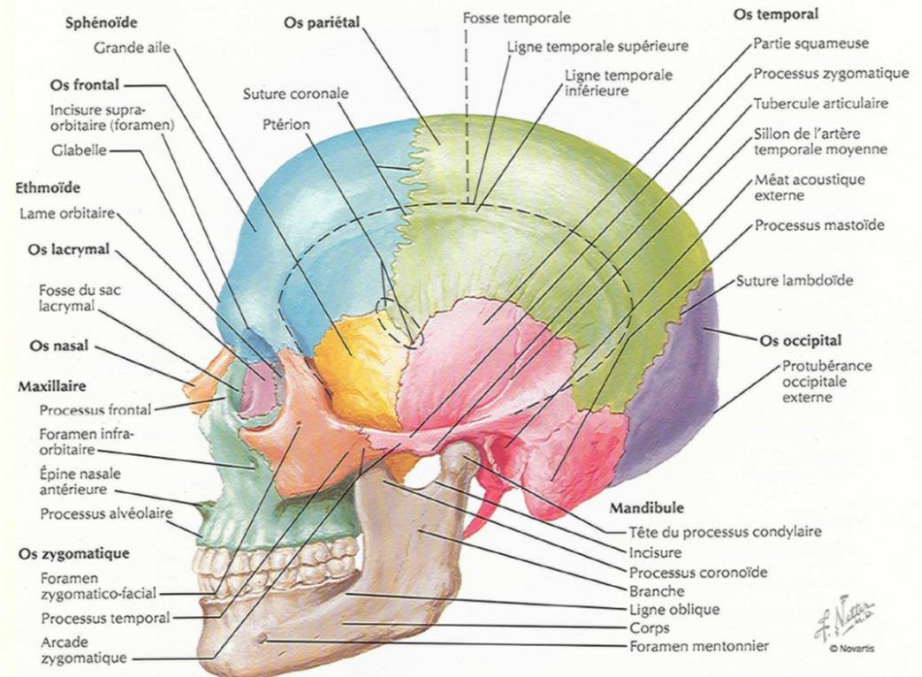

Anatomie



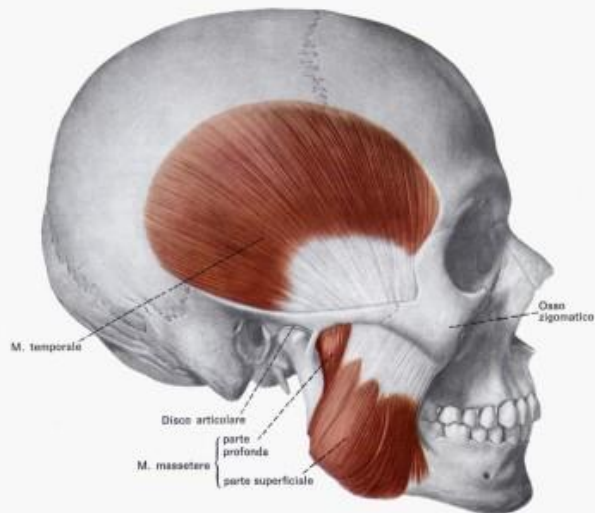

Preparazione dei muscoli masticatori del piano superficiale; si dimostrano i muscoli temporale e massetere. Di quest'ultimo si individuano le porzioni superficiale e profonda.



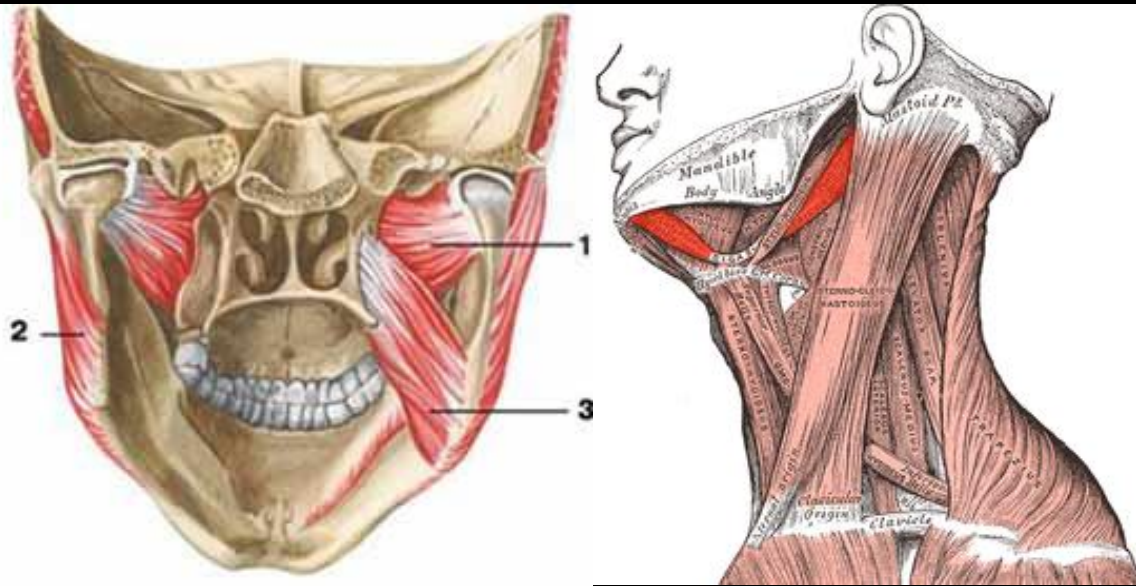

Anatomie

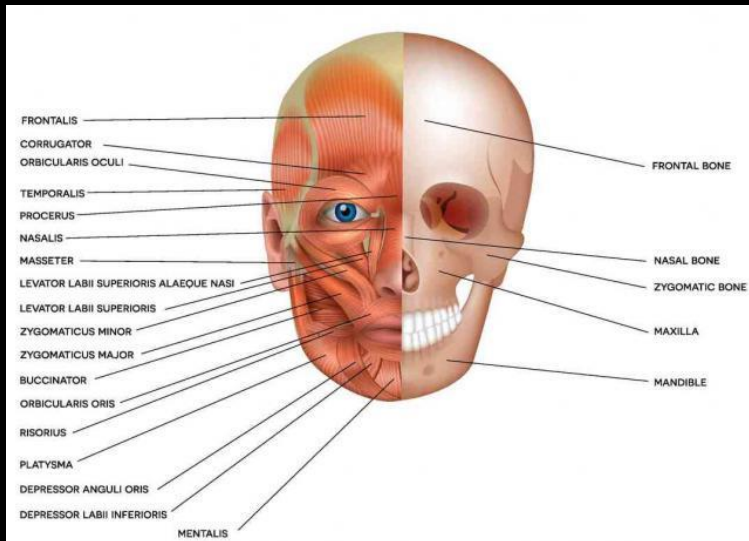

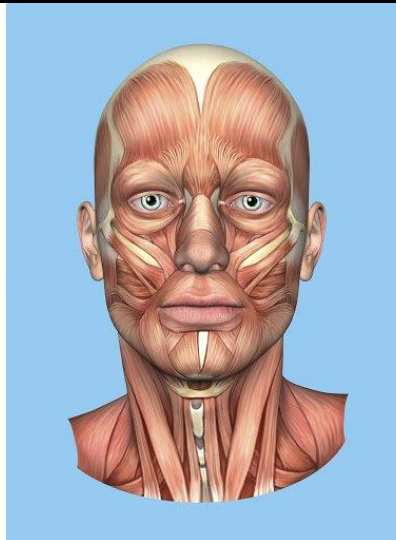

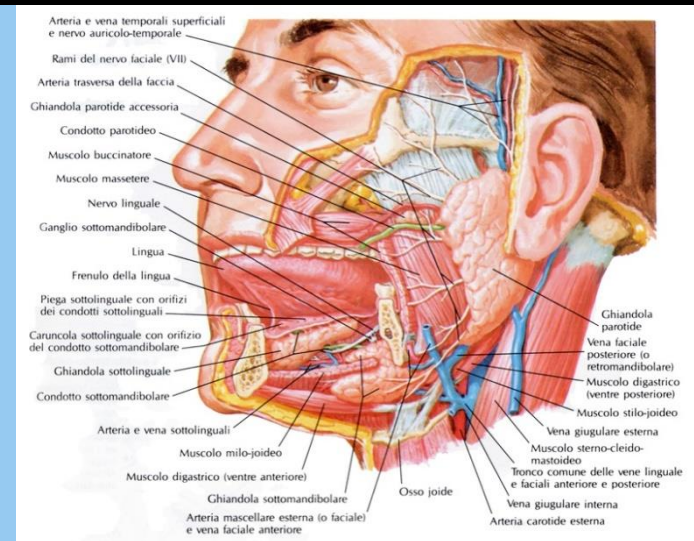

Anatomie

Tiers supérieur

Tiers moyen

Tiers inférieur



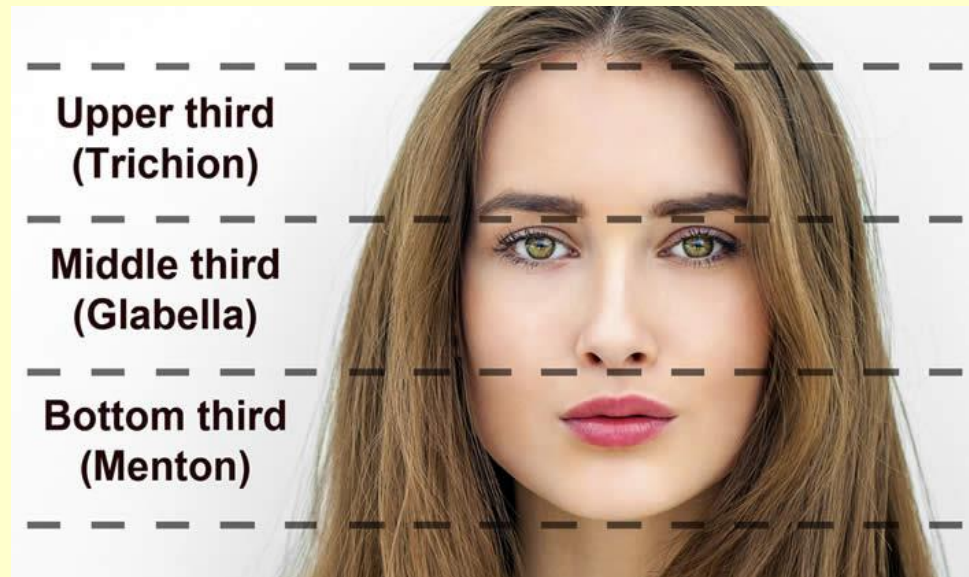

Anatomie

Tiers supérieur:

bandeau frontal

Tiers moyen:

occlusion - base crâne

Tiers inférieur:

mandibule

Anatomie

Tiers supérieur:

Tiers moyen:

Tiers inférieur:



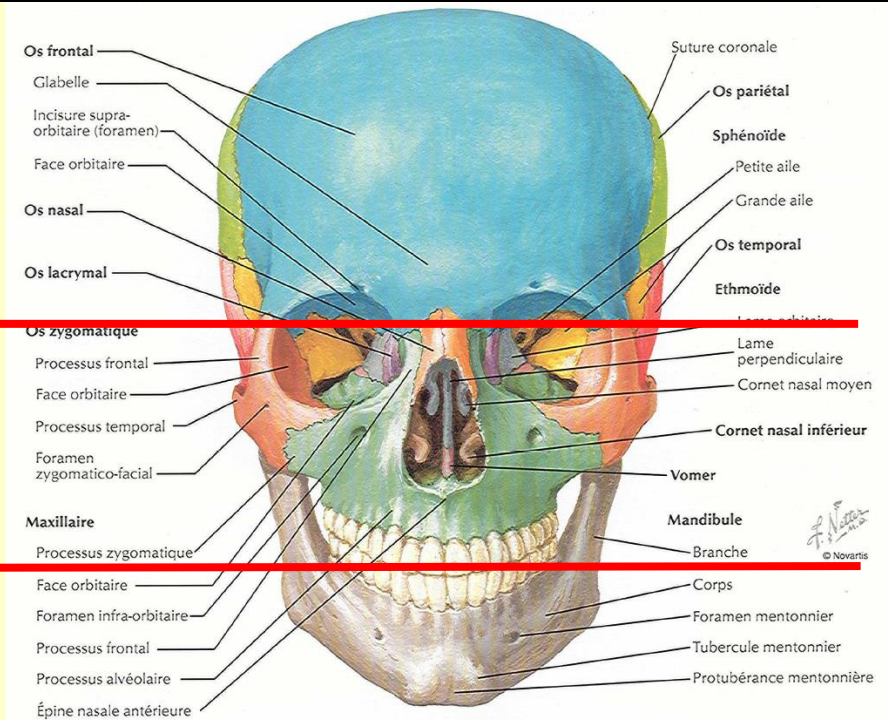

Occlusion dentaire



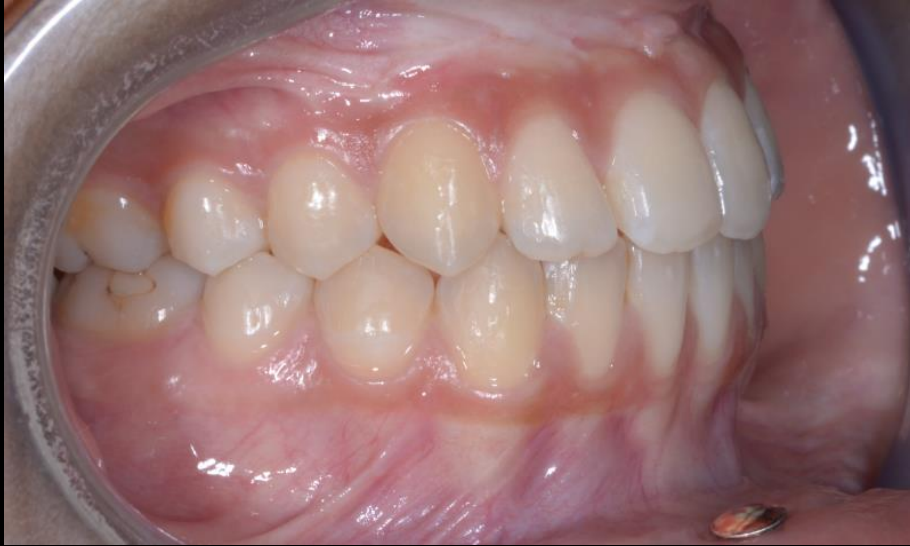

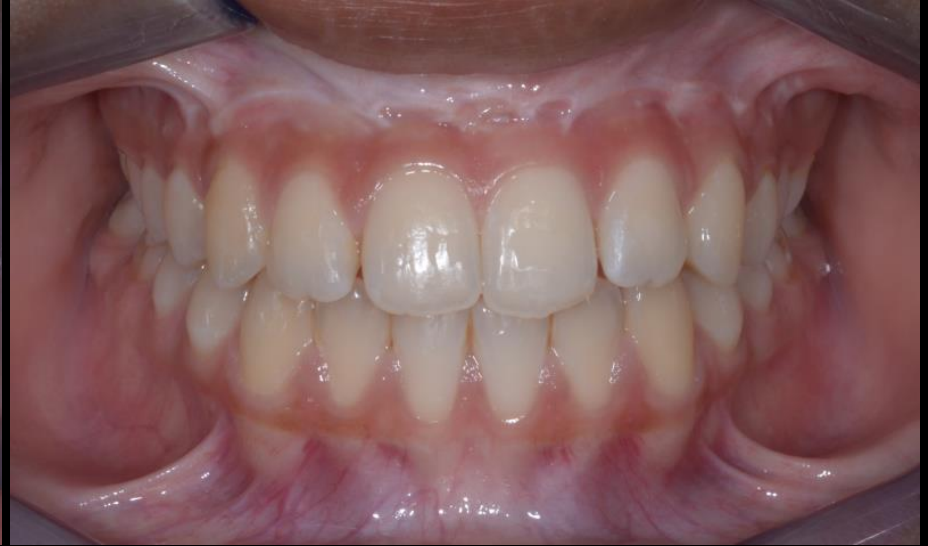

Classe dentaire



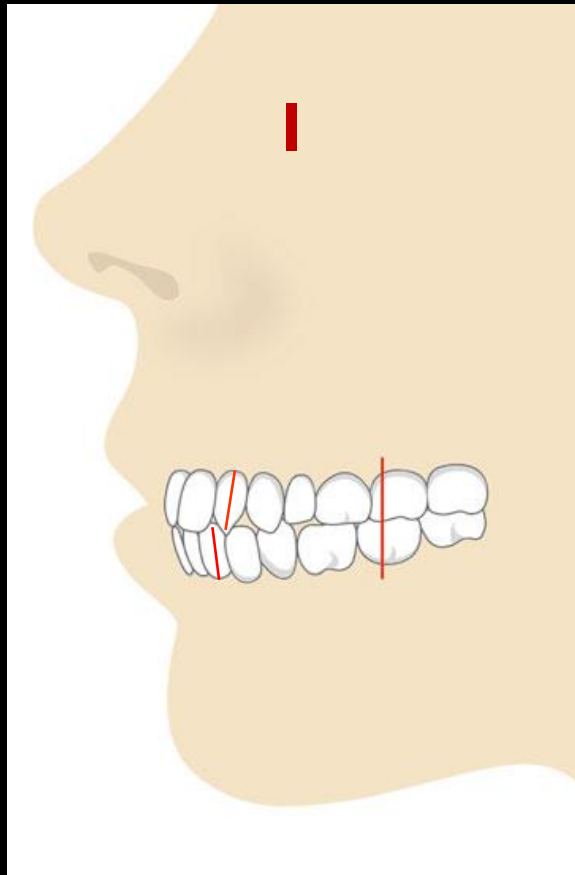

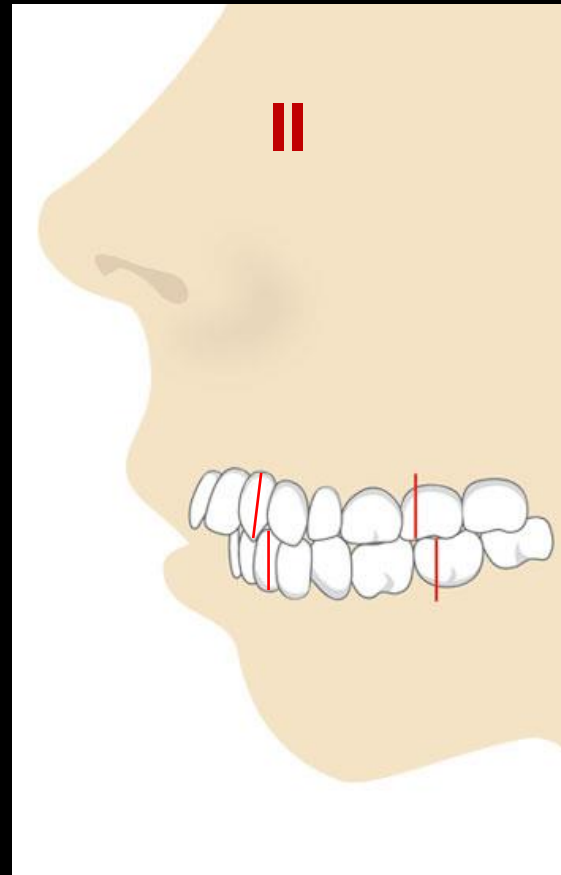

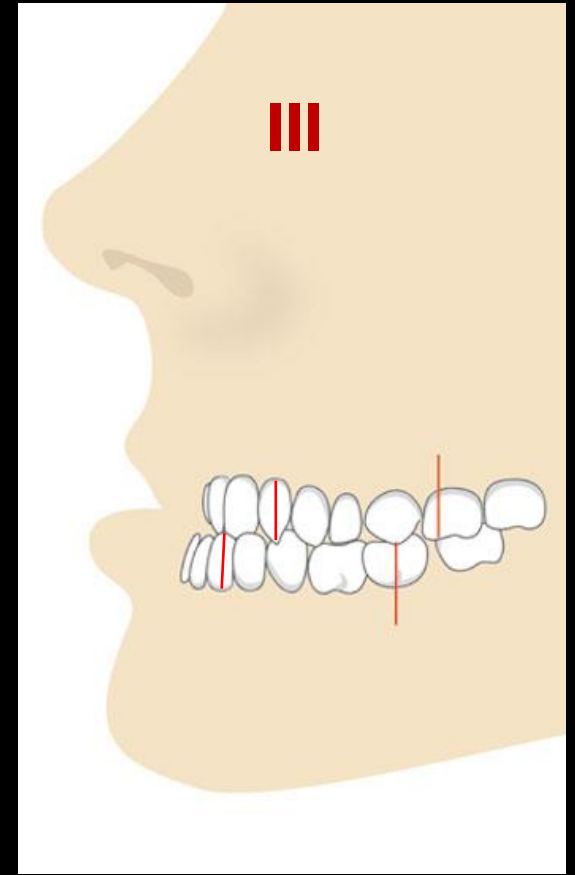

Classe dentaire I



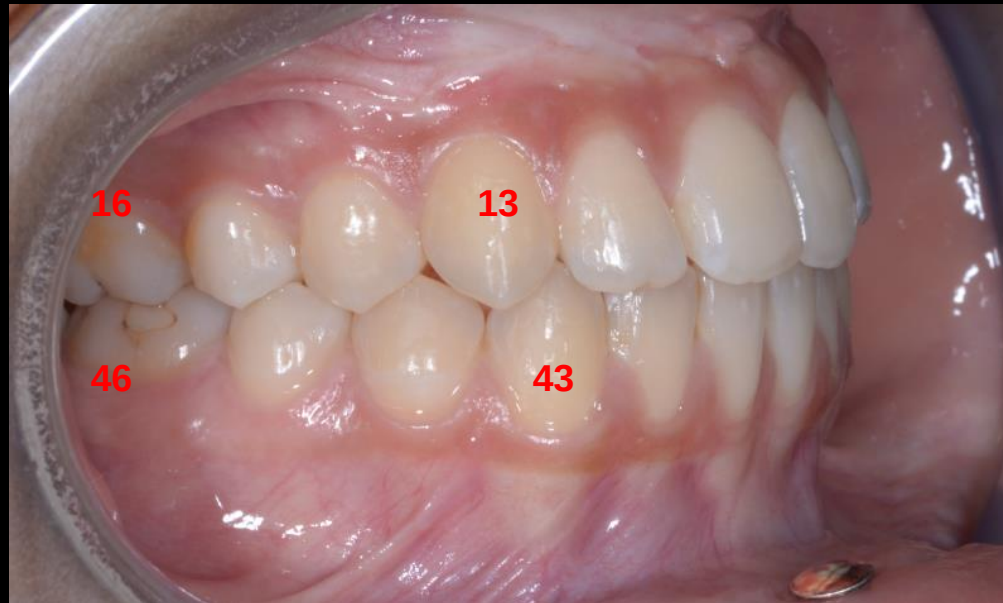

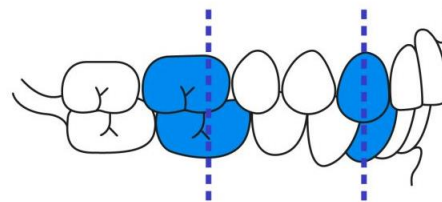

Classe I



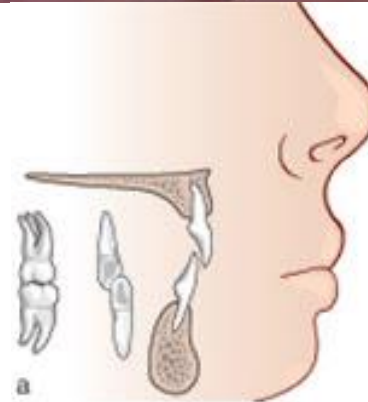

Classe dentaire II



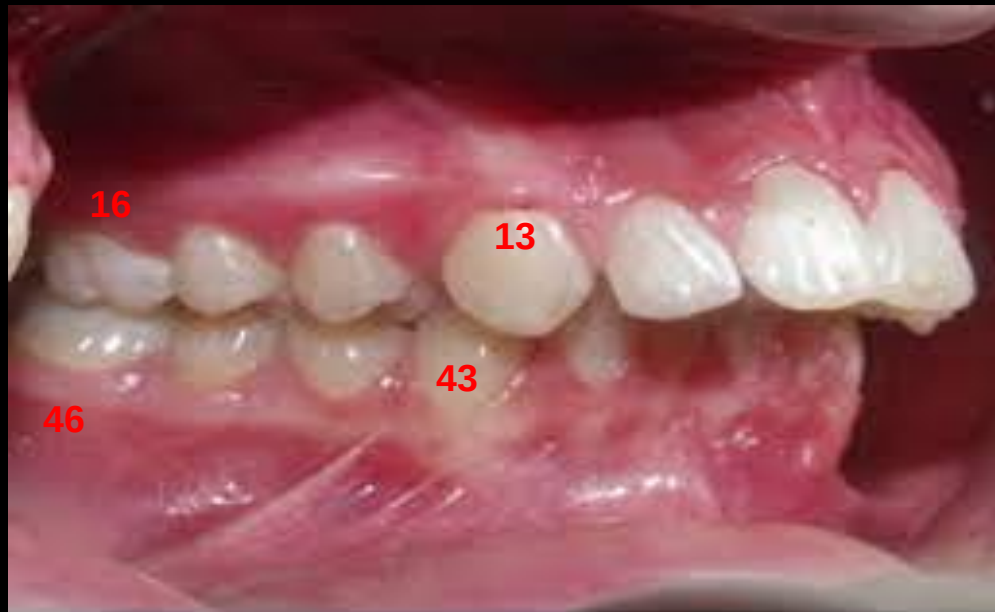

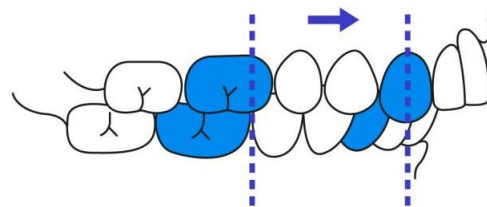

Classe II



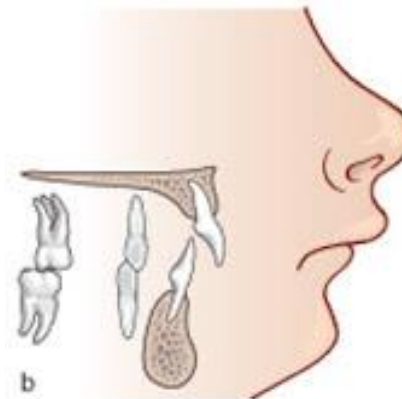

Classe dentaire III



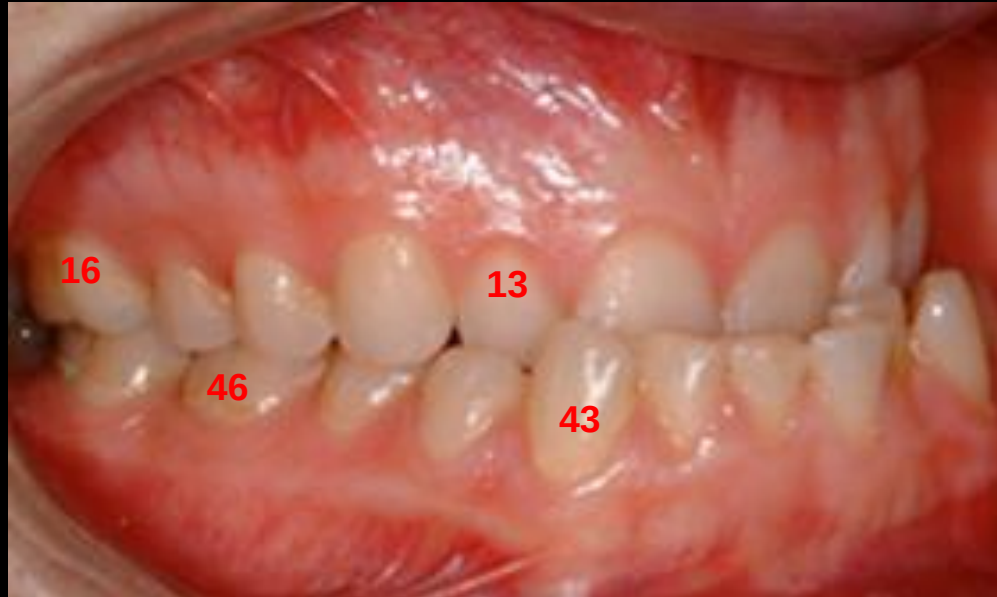

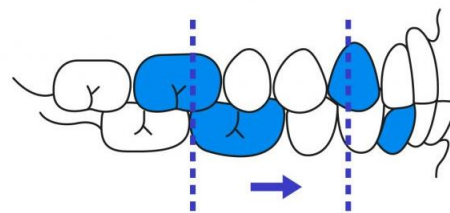

Classe III



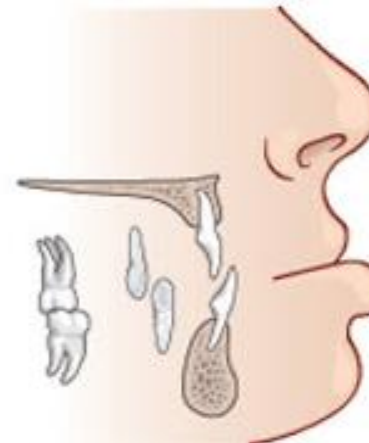

Overjet/overbite

Overjet/overbite



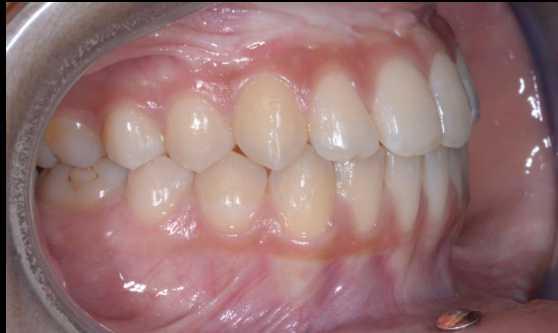

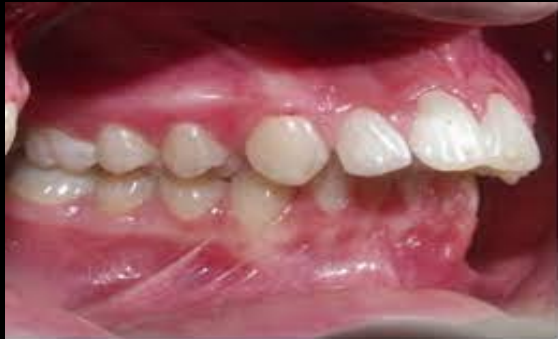

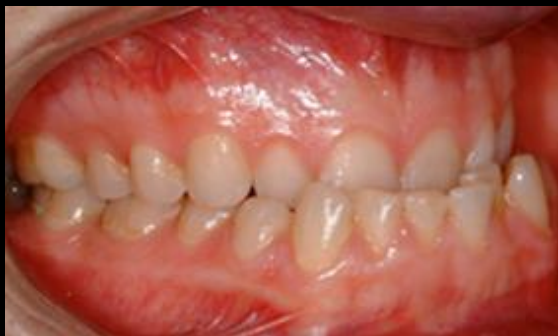

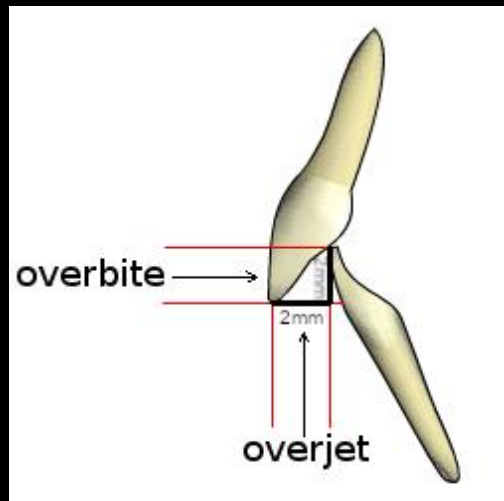

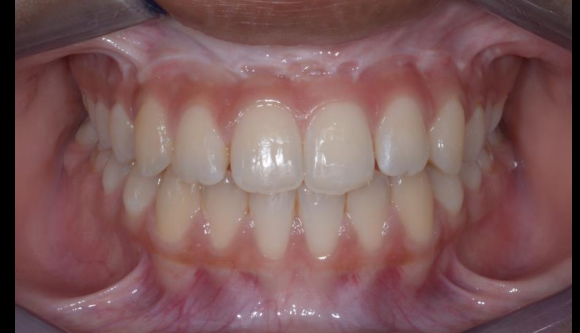

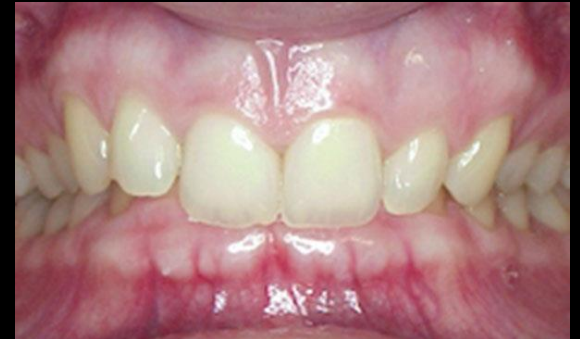

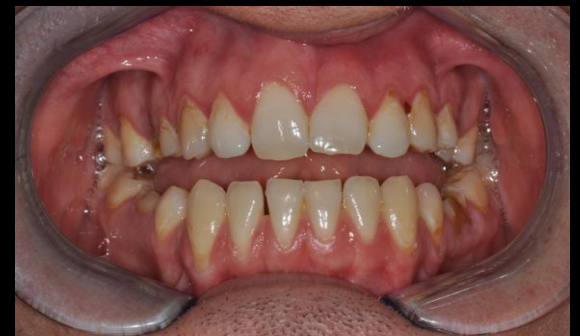

Examen clinique

- Anamnèse
- Inspection
- Palpation
- Examen fonctionnel



Examen clinique

Anamnèse

Première contact avec le/la patient/e

Motif de consultation

Evaluation de l'état général et locorégional



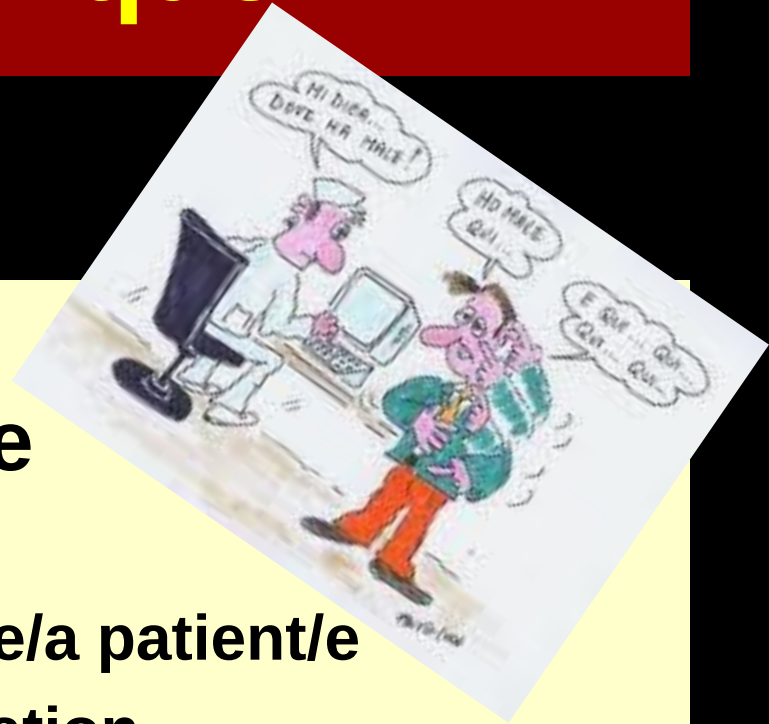

Examen clinique

Interrogation:

- **circonstances de l'accident**
- **l'orientation des impacts**
- **perte de connaissance / amnésie**



Examen clinique

Inspection

Bilatéral et comparatif



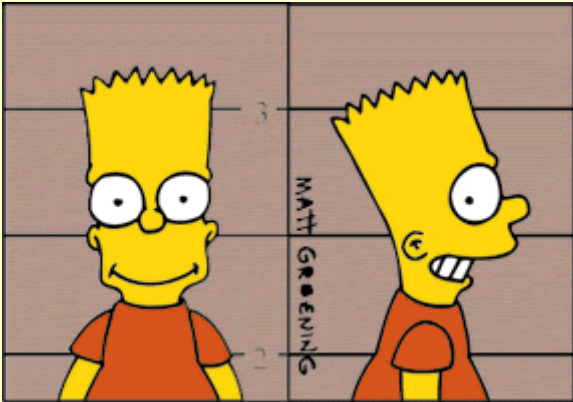

Intraoral

extraoral



Examen clinique

Inspection:

- état tégumentaire / plaies
- écoulements: épistaxis / hémorragies / LCR / salive
- hématomes / déformations



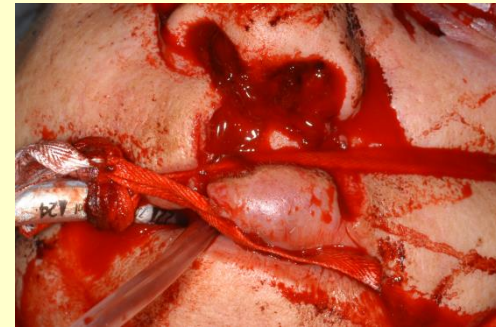

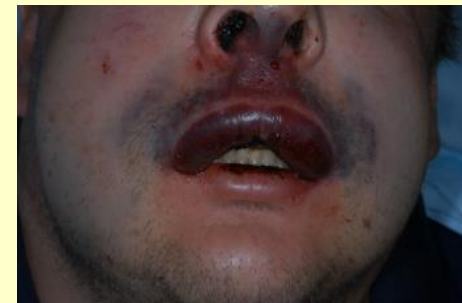

Examen clinique

Palpation:

- voûte frontale
- rebords des orbites
- pommettes
- arcades zygomatiques
- pyramide nasale
- la glabelle
- rebord basilaire de la mandibule
- endobuccal



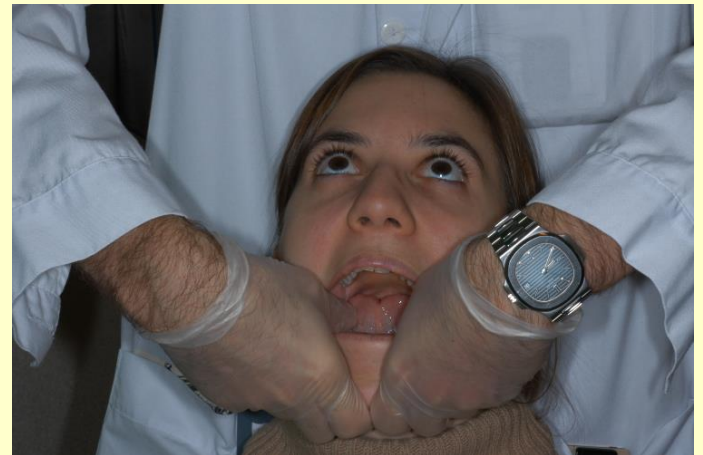

Examen clinique

Examen fonctionnel:

- sensibilité, motricité
- trouble de l'occlusion
- ouverture buccale
- mobilité oculaire





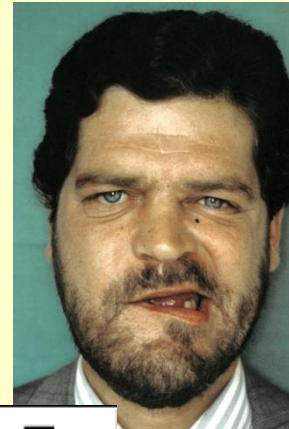

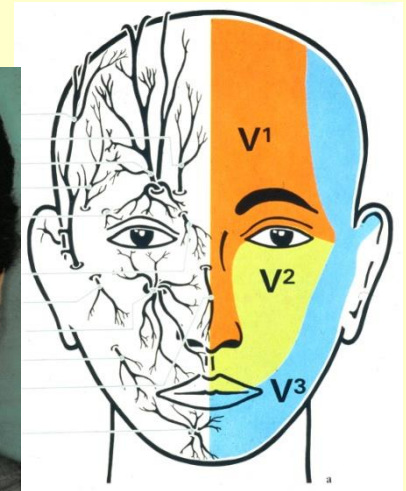

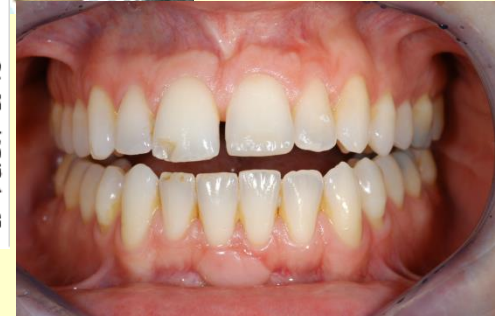

Des volontaires???

